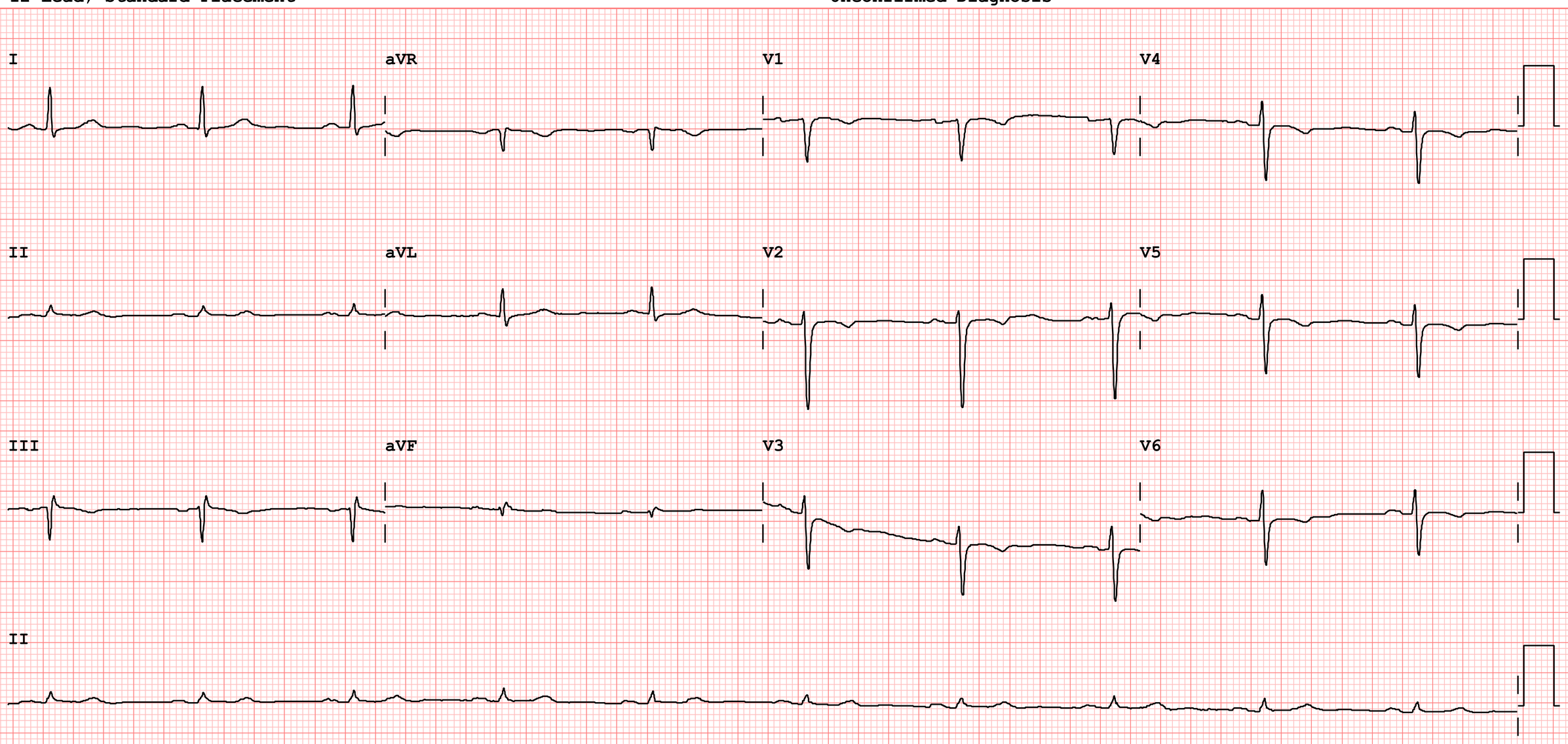
THAKKALAPELLY SRIDHAR RAO 30/09/2024 11:44:49

51 Years Male SRINIVASA HEART CENTRE,HNK,WGL.

Rate	60	. SINUS RHYTHM.....normal P axis, V-rate 50- 99
RR	1000	. VENTRICULAR PREMATURE COMPLEX.....V complex w/ short R-R interval
PR	173	. ABNORMAL R-WAVE PROGRESSION, LATE TRANSITION.....QRS area<0 in V5/V6
QRSD	107	. REPOL ABNRM SUGGESTS ISCHEMIA, DIFFUSE LEADS.....ST-T neg, ant/lat/inf
QT	413	. BASELINE WANDER IN LEAD(S) V3,V4,V5
QTcB	413	
QTcF	413	
--AXIS--		
P	3	
QRS	5	
T	3	

- ABNORMAL ECG -

12 Lead; Standard Placement Unconfirmed Diagnosis



Device: Speed: 25 mm/sec Limb: 10 mm/mV Chest: 10.0 mm/mV F 60~ 0.15-150 Hz 100B CL P?